IOP and Aqueous Chambers

Denise Goodwin, O.D., F.A.A.O.

1

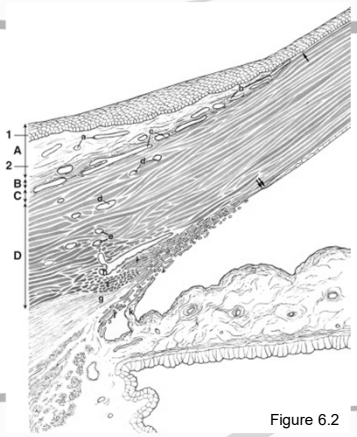


Figure 6.2

2

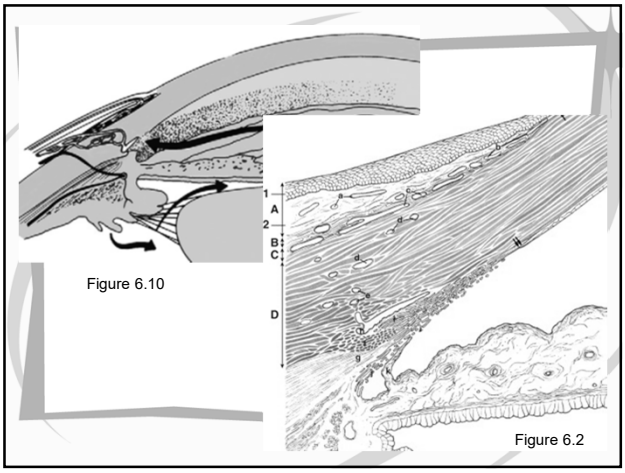
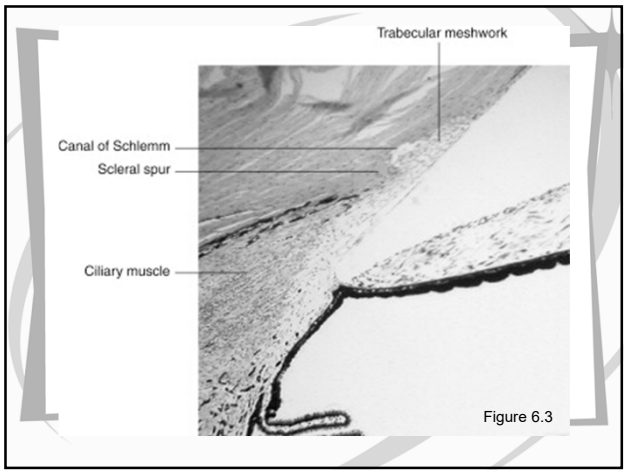


Figure 6.10

Figure 6.2

3


Trabecular meshwork
Canal of Schlemm
Scleral spur
Ciliary muscle
Figure 6.3

4


Figure 6.5

5



6

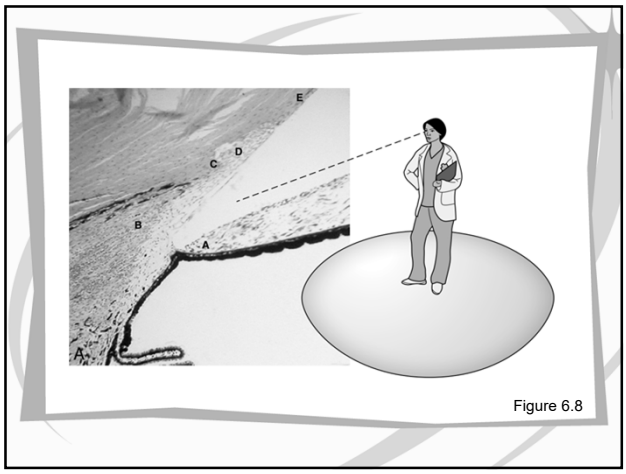
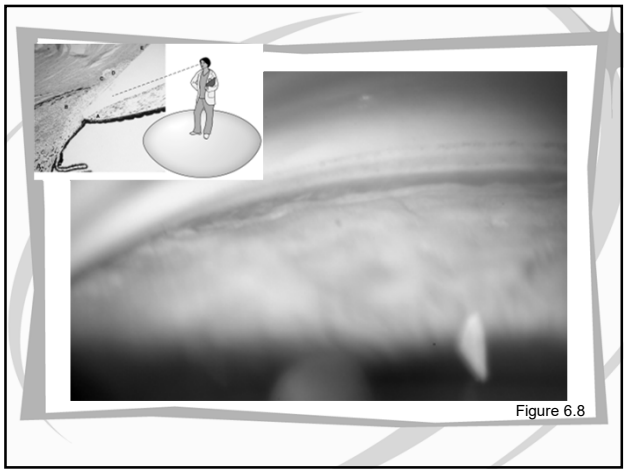
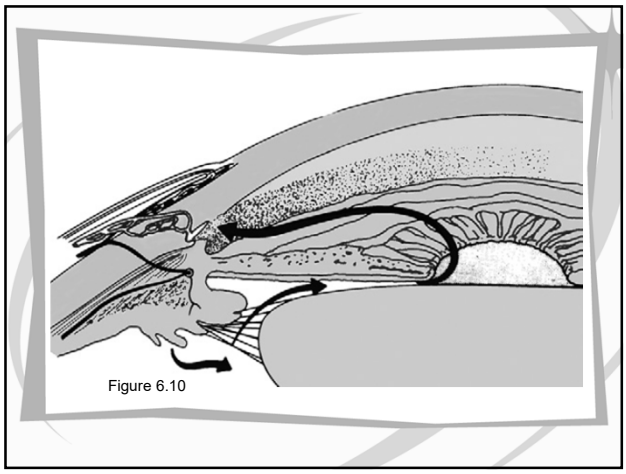


Figure 6.8

7


Figure 6.8

8


Figure 6.10

10

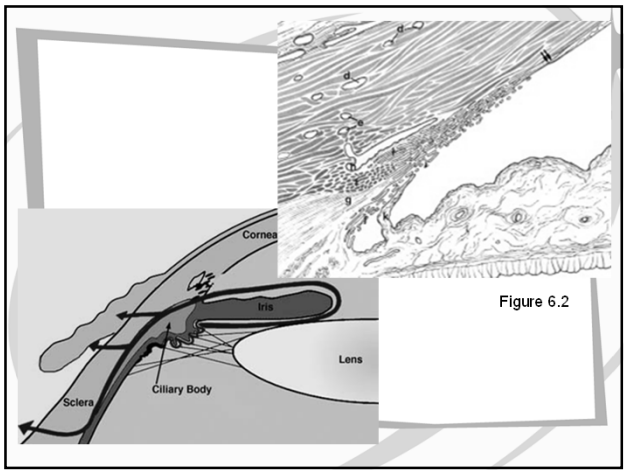


Figure 6.2

12

13